

METASTATIC CA PROSTATE



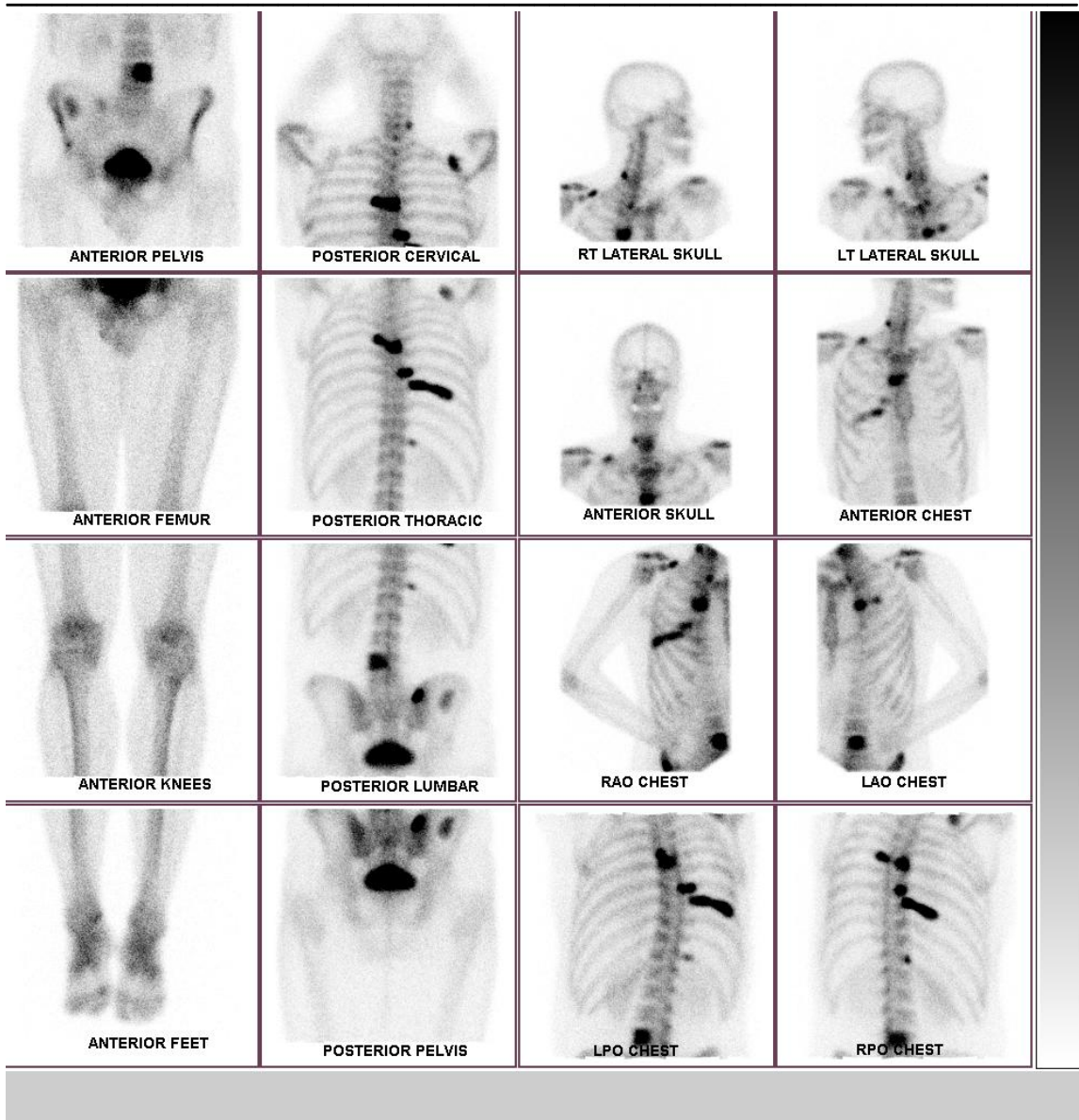

48 year old male, PSA 58, asymptomatic staging bone scan, shows avid metastases spine, ribs, right scapula & right pelvis – Stage IV disease at presentation